ISSN (Online) 2456-1177



Volume 8; Issue 1; January-June 2023



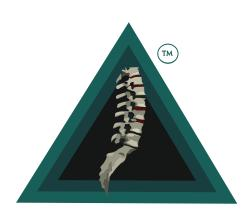

www.ijsonline.co.in



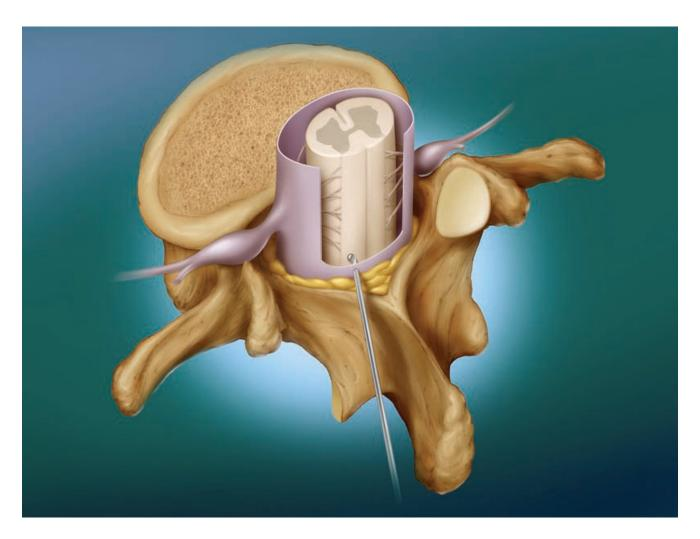

## IN THIS ISSUE

• Efficacy of Transforaminal Steroid Block for Pain Relief Due to Recurrent Lumbar Disc Herniation in Previously Operated Case of lumbar Discectomy •

- Vestigial Tail Associated to Spinal Lipomas: Report of Seven Cases
- Surgical Management of Cervical Myelopathy: Current Algorithm
- Osteoid Osteomas of Spine: From Open to Minimally Invasive Excision of the Nidus A Case series





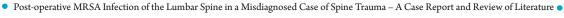

Indian Orthopaedic Research Group
www.ijsonline.co.in